

Adult Transthoracic Echocardiography Report



Name: Date: / / Age(yrs):
 Reason for the study:
 Heart rhythm: sinus/others HR (bpm):
 BP (mmHg): Gender: Weight (Kg): Height(cm):
 BSA (cm²):
 Machine type/model: Image quality: Good / Fair / Poor
 Referring physician:

Parameter	Measured value	Normal value
LEFT VENTRICLE		
Dimensions & Volumes		
IVSd (mm)		≤ 12(M) ≤ 11(F)
LVEDD (mm)		≤ 56 (M) ≤ 51(F)
LVESD (mm)		≤ 41 (M) ≤ 37(F)
PWd (mm)		≤ 12(M) ≤ 12(F)
FS (%)		(25 - 45 %)
EF (M mode) (%)		> 54(M) > 57(F)
RWT (cm)		≤ 0.42
LVM (gm)		≤ 219(M) ≤ 173(F)
LVMI (gm/m ²)		≤ 102(M) ≤ 88(F)
LVEDV (ml)		< 156(M) < 121(F)
LVESV (ml)		< 62(M) < 47(F)
MAPSE (mm)		≥ 12
Systolic Function		
EF (Biplane) (%)		> 52(M) > 54(F)
LV SVi (ml/m ²)		> 35 ml/m ²
S' Septal (cm/s)		(6.0-10.9)
S' Lateral (cm/s)		(6.7-14.6)
*LV GLS (%)		≥ 20 %
*LV 3D EF%		> 54(M) > 57(F)
Resting Wall Motion WMSI		☐ Normal ☐ Abnormal
LV thrombi / masses		☐ Absent ☐ Present
RIGHT VENTRICLE		
Dimensions		
Basal diameter (mm)		≤ 42
Mid diameter (mm)		< 36
RVOT proximal diameter (mm)		< 36
RVOT distal diameter (mm)		< 28
Systolic Function		
TAPSE (mm)		> 17
RV S velocity (cm/s)		> 9.5
Fractional area Δ (%)		> 35
Tricuspid annular S' (cm/s)		> 9.5
*Free wall GLS (%)		> 23

*: If available



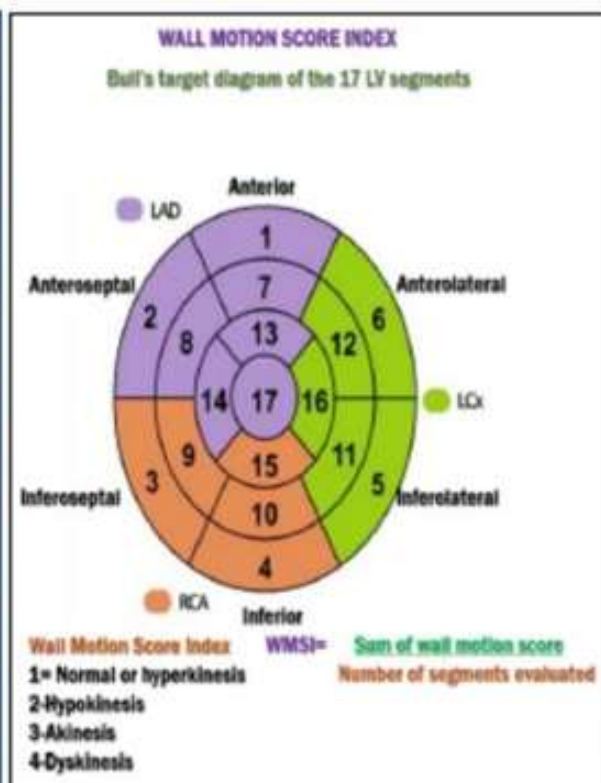

Parameter	Measured value	Normal value
AORTA & AORTIC ROOT		
Annulus (cm)		≤ 3.2(M) ≤ 2.9(F)
Sinuses of Valsalva (cm)		≤ 4.0(M) ≤ 3.6(F)
Sinotubular junction (cm)		≤ 3.6(M) ≤ 3.2(F)
Proximal ascending aorta (cm)		≤ 3.8(M) ≤ 3.5(F)

Parameter	Measured value	Normal value
RIGHT ATRIUM, IVC & Tricuspid Regurgitation (if any)		
RAVi (ml/m ²)		< 30(M) < 28(F)
IVC diameter (mm)		< 21
IVC collapsibility (%)		> 50
TR jet velocity (m/s)		< 2.8
Estimated PASP (mmHg)		< 31